



# maxresorb® & maxresorb® inject

#### **INNOVATIVE BIPHASIC CALCIUM PHOSPHATE**

Scientific and clinical evidence



### botiss regeneration system

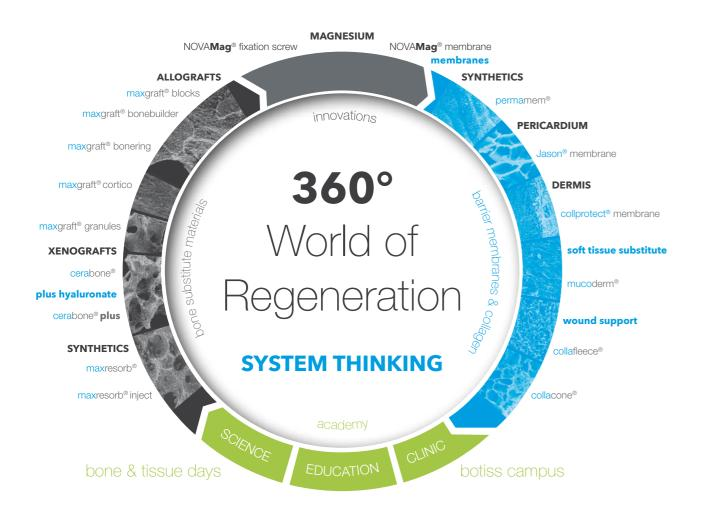

#### Development / Production / Distribution



Synthetic biphasic



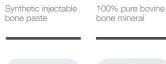



NOVA**Mag**®

magnesium screw



NOVA**Mag**®

magnesium membrane



cerabone®





cerabone® plus

cerabone® mixed

with hyaluronate

Jason® membrane

Native pericardium GBR / GTR



maxgraft®

collprotect® membrane





mucoderm<sup>®</sup>

maxgraft® cortico





collacone®

maxgraft®

bonering

allogenic bone ring





maxgraft<sup>®</sup>

bonebuilder

Patient matched

allogenic bone implant

Collagen hemostat (Sponge)

# Bone physical - chemical - biological

Bone is a highly specialized tissue with properties strongly adapted to its supporting and skeletal function. Bones are composed of ~65% inorganic matrix, the mineral phase, ~25% organic phase and ~10% water.

The main component of the mineral bone phase (~90%) is hydroxyapatite (biological apatite). This inorganic part is responsible for the high stability and compressive strength of the bone.

The organic phase mainly consists of collagen type I (~90%) being accountable for elasticity (tensile strength, ductility). Basis for bones' resistance to different mechanical forces is the interplay of collagen fibrils, non-collagenous proteins and deposited mineral crystals.

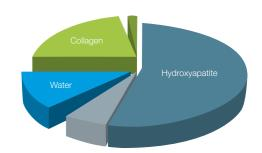

Organic Substances

~90% Collagen ~97% Collagen type I ~3% Collagen type III

Proteins Proteoglycans Glycosaminoglycans Lipids

#### Inorganic substances

-90% Hydroxyapatite ~10% Magnesium Sodium ~10% Amorphous basic substance

Fluorine Chlorine

#### Bone structure

Bones are constructed according to a lightweight principle; the structure enables a very high stability accompanied by a relatively low weight. The composition on the periphery is very compact (cortical bone, compacta), while the inner part is less densely structured with lattice-shaped bone trabeculae (cancellous bone).

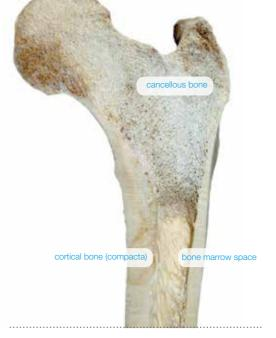

Femoral bone - outer cortical and inner cancellous bone clearly recognizable



Human unicortical bone block

# Bone biology and remodeling

#### **COMMUNICATION OF CELLS**

Despite its high stability bone is in no way a rigid tissue, but is characterized by a high metabolism and is subject to constant remodeling. This dynamic is necessary to save the skeleton from degradation by the reparation of structural damages (micro fractures).



Active osteoblasts on bone substitute materia

Furthermore, the continuous rebuilding serves to adapt the micro structure of the bone (direction and density of trabeculae) to changing loads. These adaptations are the reason for bone atrophy following missing load (e.g. atrophy of the jaw bone after tooth loss).

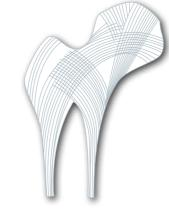

Wolff's law - bone density and structure adapt to changes in load

Three different types of bone cells contribute to bone remodeling. The degradation of old bone matrix is carried out by osteoclasts. In the course of this process so called resorption lacunae are built that afterwards are filled with new bone matrix by cells called osteoblasts. The osteoblasts are sealed by the mineralization of the extracellular matrix. These mature bone cells that are no longer able to produce osteoid are called osteocytes. Osteocytes are involved in the formation and restructuring of the bone and are therefore important for maintaining the bone matrix.

#### Bone remodeling

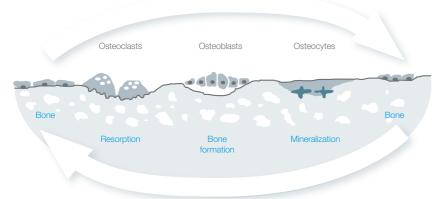

Balance between bone degradation by osteoclasts and bone formation by osteoblasts.

# Bone and regeneration techniques

#### THE USE OF BONE GRAFT MATERIALS

Bone graft materials are applied to replace and regenerate bone matrix lost by various reasons such as tooth extraction, cystectomy or bone atrophy following loss of teeth or inflammatory processes. For the filling of bone defects the patient's own (autologous) bone is considered the "gold standard", because of its biological activity due to vital cells and growth factors<sup>1</sup>. Nevertheless, the harvesting of autologous bone requires a second surgical site associated with an additional bony defect and potential donor site morbidity.

In addition, the quantity of autologous bone is limited. Today, due to a progressive development, bone graft materials provide a reliable and safe alternative to autologous bone grafts.

Clinicians can choose between a variety of different bone graft materials and augmentation techniques. Bone graft materials are classified by their origin into four groups (see classification on right side).

#### The GBR/GTR technique

The principle of Guided Bone Regeneration (GBR) or Guided Tissue Regeneration (GTR) is based on the separation of the grafted site from the The application of bone graft material into the de-

Guided Tissue Regeneration (GTR)

tation. European Journal for Dental Implantologis

surrounding soft tissue by placing of a barrier fect prevents the collapse of the membrane, membrane. Membranes act as a barrier to avoid acting as a place holder for the regenerating bone the ingrowth of the faster proliferating fibro- and as an osteoconductive scaffold for the ingblasts and/or epithelium into the defect and to rowth of blood vessels and bone forming cells.

Guided Bone Regeneration (GBR)

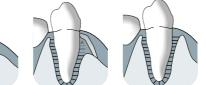











bone graft material for volume stability of the grafting site, is recom-



maxresorb® 0.8 - 1.5 mm

maxresorb® 0.5 - 1.0 mm

# Classification

#### **Autologous**:

- Patient's own bone, mostly harvested intraorally or from the iliac crest
- Intrinsic biologic activity

#### Allogenic:

- Bone from human donors (multi-organ donors or femoral heads of living donors)
- Natural bone composition and

#### Xenogenic:

- From other organisms, mainly bovine origin
- Long-term volume stability

#### maintain the space for controlled regeneration of **Alloplastic:**

- Synthetically produced, preferably calcium phosphate
- No risk of disease transmission

Illich et al. (2011). Concise review: induced pluripotent stem cells and lineage reprogramming: prospects for bone regeneration. Stem cells Rothamel et al. (2012). Clinical aspects of novel types of collagen membranes and matrices - Current issues in soft- and hard-tissue augmen-

# Development of bone regeneration materials usage of calcium phosphates

The benefit of calcium phosphate ceramics as bone regeneration materials was realized long ago, as they are the main component of bones and therefore provide an excellent biocompatibility without any foreign body reactions.

In contrast with the first solely bioinert biomaterials, the advantages of calcium phosphates are their bioactive properties as well as their resorbability. Calcium phosphates support the attachment and proliferation of bone cells and undergo a natural remodeling process that includes osteoblasts and osteoclasts and that is characterized by an initial integration of the material into the surrounding bone matrix and a gradual degradation. Among the calcium phosphates, hydroxyapatite (HA), alpha-tricalcium phosphate (α-TCP) and betatricalcium phosphate (β-TCP) or biphasic CaPs are most commonly used as bioceramics. Compared to all other calcium phosphates, hydroxyapatite shows the slowest solubility, therefore providing the highest stability. By contrast, the alkaline  $\beta$ -TCP demonstrates a higher solubility and thereby fast resorption kinetics.

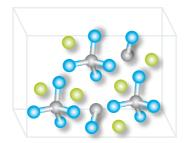

Hydroxyapatite (HA)  $Ca_{10}(PO_4)_6(OH)_2$ 

Beta-tricalcium phosphate (β-TCP)  $Ca_3(PO_4)_2$ 

An ideal bone regeneration material should be resorbed in pace with new bone matrix formation. The basic principle of the biphasic calcium phosphates is a balance between the stable hydroxyapatite, which can be found years after the implantation, and the fast resorbing β-TCP. Bone regeneration materials based on mixtures of HA and  $\beta$ -TCP have successfully been applied in dental regenerative surgery for more than 20 years.



# The ideal composition:

# biphasic calcium phosphates

The resorption properties of biphasic calcium phosphates can be changed by varying the mixing ratio of HA and  $\beta$ -TCP. A HA/ $\beta$ -TCP ratio between 65:35 and 55:45 has been proven particularly suitable in many studies<sup>3,4</sup> and offers a controlled resorption with parallel bone formation<sup>5,6</sup>.

injectable bone paste

#### Injectable calcium phosphates – cements and putties

Bone regeneration materials based on calcium phosphates are available as powders, granules and as porous blocks. The development of injectable bone regeneration materials started with the discovery of calcium cements in the 90's7. Cements result from the mixing of calcium phosphate powder with an aqueous solution. Following application, the hardening occurs in vivo. Cements create the possibility for several minimal invasive therapies of bony defects and offer an easier handling in many indications. The main disadvantage of the calcium phosphate cements is the reduced vascularization - Besides phosphate, the main and natural remodeling experienced due to the stiffness and lack of interconnecting pores within the polymerised matrix. By mixing calcium phosphate granules with a water-based gel made of nano/micro hydroxyapatite granules (nano/micro HA) a moldable and non-hardening bone paste (putty) can be created. An example of such a non-hardening putty is maxresorb® inject.

Putties offer two significant advantages over cements: First, their increased porosity allows for the ingrowth of blood vessels and bone tissue, resulting in a fast and complete integration into new bone matrix and a rapid natural remodeling. Second, due to their large surface area, the nano/micro HA particles exhibit a high biologic activity resulting in an osteostimulative effect of these putties. Nano/micro HA particles support the adhesion of bone cells and thereby a fast formation of new bone as well as a fast particle degradation, offering additional space for the ingrowth of bone tissue.

#### **CALCIUM**

- Alkaline earth metal
- One of the most common elements
- Essential mineral for humans
- Important for regulation of metabolism
- component of bone

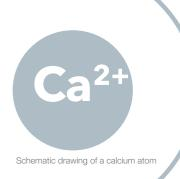

<sup>&</sup>lt;sup>3</sup> Gauthier et al. (1999). Elaboration conditions influence physicochemical properties and in vivo bioactivity of macroporous biphasic calcium phosphate ceramics. Journal of materials science. Materials in medicine 10:199-204.

Schwartz et al. (1999). Biphasic synthetic bone substitute use in orthopaedic and trauma in medicine 10:821-825

<sup>&</sup>lt;sup>5</sup> Daculsi (1998). Biphasic calcium phosphate concept applied to artificial bone, imposting and injectable bone substitute. *Biomaterials* 19:1473–1478.

Ducheyne et al. (1993). The effect of calcium phosphate ceramic comp ture on in vitro behavior. I. Dissolution. Journal of biomedical materials research 27:25-34 Brown and Chow (1985). Dental restorative cement pastes. US Patent 4'518'430, Am can Dental Association Health Foundation, USA.

# maxresorb®

# INNOVATIVE BIPHASIC CALCIUM PHOSPHATE



maxresorb® is an innovative, safe, reliable, and fully synthetic bone substitute material that is characterized by controlled resorption properties and outstanding handling characteristics.

maxresorb® is composed of 60% slowly resorbing hydroxyapatite (HA) and 40% fast resorbing beta-tricalcium phosphate (β-TCP). The unique synthesis-based production process ensures a completely homogenous distribution of both mineral phases. The peculiar composition of maxresorb® promotes fast formation of new vital bone, while ensuring a long-term mechanical and volume stability. The osteoconductivity of maxresorb® is achieved by a matrix of interconnecting pores with an overall porosity of ~80% and a very rough surface. The nano-structured surface facilitates the uptake and adsorption of blood, proteins, and stem cells and promotes cell differentiation and osseous integration. maxresorb® offers a reliable alternative to bovine bone in a variety of indications.

## Properties of maxresorb®

- 100% synthetic and resorbable
- Very high interconnected porosity
- Very rough and hydrophilic surface
- Safe, reliable and sterile
- 60% HA/40% beta-TCP
- Osteoconductive



Incident light microscopy of

# Ceramic slurry Foaming Solidification/Drying Porous ceramic body Granulation/Cutting Sintering > 1000°C Packaging /γ-Sterilization

maxresorb® – absolute safety and phase purity

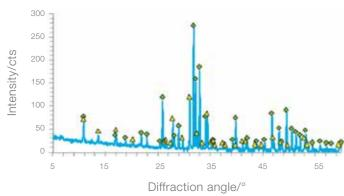

Safety by phase purity – x-ray spectroscopy of maxresorb®, Prof. Dr. C. Vogt, University of Hanover, all peaks can be assigned to HA (yellow) or  $\beta\text{-TCP}$  (green).

#### **INDICATIONS:**

Implantology,
Periodontology and
Oral and CMF Surgery

- Sinus lift
- Ridge augmentation
- Intraosseous defects
- Osseous defects
- Furcation defects
- Extraction sockets

# maxresorb® inject

# INNOVATIVE SYNTHETIC INJECTABLE BONE PASTE

maxresorb® inject is a highly innovative, injectable and non-hardening bone graft paste. The unique pasty material is composed of a water-based gel with nano-hydroxyapatite particles and biphasic maxresorb® granules (composed of 60% HA and 40%  $\beta\text{-TCP}$ ), therefore showing an improved resorption profile.

The active nano-HA particles provide a large surface promoting cell-biomaterial-interaction. This leads to a fast cellular resorption and fast new bone formation, while the included maxresorb® granules support the volume maintenance. maxresorb® inject is gradually replaced by mature new bone.

The highly viscous paste allows perfect shaping and molding. It shows optimal fitting to the defect contours and bonding to the surrounding bone surface.



Easy handling and moldability of maxresorb® inject



maxresorb® inject syringe

# Properties of maxresorb®

- Non-hardening bone paste
- Injectable and easy handling
- Viscous and moldable
- Optimal adaptation to surface contours
- 100% synthetic, safe and resorbable
- Active nano/micro HA particles

#### **INDICATIONS:**

Implantology,
Periodontology and
Oral and CMF Surgery

- Sinus lift
- Intraosseous defects
- Extraction sockets
- Osseous defects
- Small, contained defects
- Furcation defects

maxresorb® inject resorption profile **Four-phasic activity** 

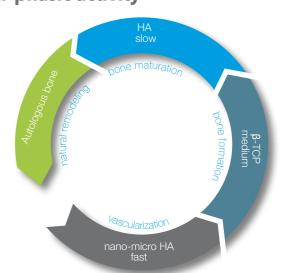

f 8

# Product Specifications maxresorb® maxresorb® granules

# maxresorb® inject



# Biology as a model

#### Interconnected porosity



The unique production process leads to porous ceramics, resembling the structure of human cancellous bone with fully interconnected pores.

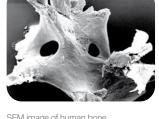



porosity of

These interconnected pores are like tunnels within the material, providing access for fluids (blood) and also giving space and a surface for Relevance of the the ingrowth and migration of cells and blood vessels, thereby enabling the formation of new bone not only superficially but also inside the par-

structure of bone regeneration materials





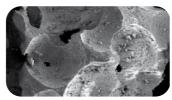

SEM image of maxresorb®

#### **Macro - guidance**

Rapid vascularization Osteoconduction Bone formation in pores

#### **Micro - communication**

Ingrowth of cells Blood uptake by capillary effects

#### Nano - nutrition

Adhesion of cells, proteins (growth factors) and nutrients

#### Rough surface -

ticles.

#### optimal condition for adhesion of cells and proteins

Beside safety, the advantage of synthetic materials lies in the reproducibility and ability to influence the structure. Due to a unique production process, maxresorb® has a very rough surface. This roughness is the basis for the osteostimulative effect of maxresorb®. Proteins, such as growth factors, adhere to the surface and support the



very rough surface

bony regeneration. Moreover, the nanostructured surface promotes the adhesion of cells and also their final differentiation. Likewise, the excellent hydrophilicity of maxresorb® is based on its surface roughness. Blood is very quickly absorbed, and proteins (e.g. growth factors) from the blood adhere to the inner and outer particle surface, promoting regeneration and integration.

Excellent blood up







Blood uptake of philic surface)

Hydrophobic material in contact with blood

### In vitro research

Proliferation of osteoblasts on maxresorb®
Prof. Dr. Dr. D. Rothamel,
Clinic Mönchengladbach, University Düsseldorf
Germany

The nanostructured surface of maxresorb® provides ideal conditions for the adhesion of osteoblasts. *In vitro* experiments demonstrated a fast proliferation of osteoblasts on maxresorb® granules.

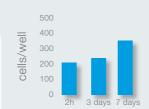

Proliferation of SaOs-2 osteoblast-like cells on maxresorb®

After only seven days a dense colonization of cells was observed.

The improved attachment and proliferation of osteoblasts promote the osseous regeneration, resulting in a fast integration of the particles into the newly formed bone matrix.

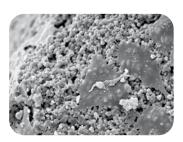

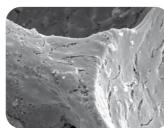

Osteoblasts on maxresorb® three and seven days after seeding

#### **Osteoblasts:**



- Small, mononuclear cells, of embryonic mesenchymal cell origin
- Responsible for bone formation
- Settle on bone and release a collagenous basic substance (osteoid) into the intercellular space

#### **Osteoclasts:**



- Multi-nuclear giant cells formed by fusion of mononuclear progenitor cells of the bone marrow
- Main task is the resorption of bone substance by releasing protons (pH reduction) and proteolytic enzymes

# Research with growth factors— Adsorption and release of BMP-2 from maxresorb®



In-vitro experiments show that maxresorb® can be loaded with up to 6 mg BMP-2/g (A). A two-stage, controlled exponential release of bound growth factors (B) indicates that maxresorb® is especially suitable to support the osseous integration8.

## In-vitro experiments from Prof. Dr. H. Jennissen and Dr. M. Laub, University of Duisburg-Essen/Morphoplant GmbH, Germany

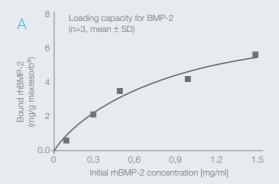

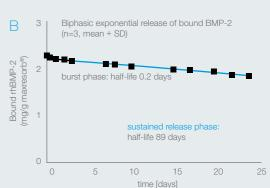

### Research with stem cells

maxresorb® supports the differentiation of stem cells In-vitro experiments from Prof. Dr. B. Zavan and Prof. Dr. E. Bressan, University of Padova, Italy

Collagen, osteopontin, osteonectin and osteocalcin are proteins that are expressed from progenitor cells after they start to differentiate into osteoblasts. All of these marker proteins could be detected 14 days after seeding of stem cells on maxresorb® granules, indicating the correct differentiation of the stem cells9.

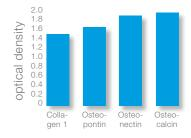

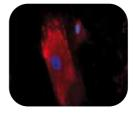

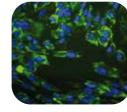

Immunofluorescence staining of stem cells grown on maxresorb®; red – osteopontin, green – osteocalcin

<sup>9</sup> Bressan et al. (2012). Donor age-related biological properties of human dental pulp stem cells change in nanostructured scaffolds. *PLoS One* 7:e49146.

<sup>&</sup>lt;sup>8</sup> Zurlinden et al. (2012). Immobilization and Controlled Release of Vascular (VEGF) and Bone Growth Factors (BMP-2) on Bone Replacement Materials. *Biomedical Engineering / Biomedizinische Technik* 57.

# In-vivo pre-clinical testing

#### Enhanced bone formation and controlled resorption of maxresorb®

Histomorphometric and degradation study of maxresorb® in critical size defects in rabbits

Prof. Dr. J. L. Calvo-Guirado, University of Murcia, Spain

Critical size defects were created in the tibia of rabbits and filled with maxresorb®. Nearly complete closure of the cortical defect after only 15 days. After 60 days, increase of medullary radiopacity, resembling cancellous bone<sup>10</sup>. The percentage of maxresorb® after 60 days is 27%.

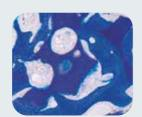













Radiographic image with corresponding thermal images showing the increase in radiopacity in the cortical and medullary zone

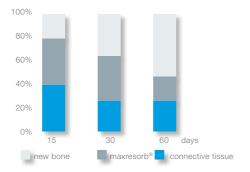

Histomorphometric results - percentages of new bone, maxresorb® and connective tissue

# Predictable results for sinus floor elevation with maxresorb®

Results of a sinus lift study from Prof. Dr. Dr. D. Rothamel, Clinic Mönchengladbach, University Düsseldorf, Germany and Dr. D. Jelušić, Privat Clinic Opatja, Croatia<sup>11</sup>

In a prospective randomized clinical study on 30 + 30 patients maxresorb® was compared to a pure beta-TCP for the indication of two-stage sinus floor elevation. Application of maxresorb® led to highly predictable bone regeneration with better volume maintenance and radiological graft homogeneity compared to beta-TCP.

Following a healing phase of six months, biopsies from trephines taken at implant bed preparation demonstrated the osteoconductive properties of maxresorb®, supporting the formation of new bone matrix. Three-dimensional radiological control images showed an excellent volume stability of the grafts, facilitating the insertion of the planned implants. No implant failures were observed in a first follow-up one year post-operative, emphasizing the safety and reliability of the biphasic material.

#### **HISTOLOGY**

of a trephine biopsy



Biopsy of trephine taken six



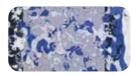

Computer-assisted histomor phometric analysis

Fast integration and natural remodeling of maxresorb® inject In vivo results of maxresorb® inject for filling of femoral defects in rats, Prof. Dr. R. Schnettler, University of Gießen, Germany

Only three weeks after implantation, particles are covered by a layer of new bone matrix. A close contact between the newly formed bone and both components of the material ( $\beta$ -TCP and HA) can be seen.

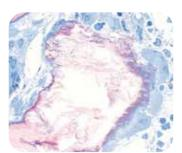

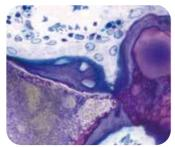



Active osteoblasts (right picture) and osteoclasts (left picture) on the surface of the HA as well as the  $\beta$ -TCP component.

The presence of these cells is a sign for the natural remodeling of maxresorb® inject, with a degradation by osteoclasts and formation of new bone matrix by osteoblasts.

#### CLINICAL CASE sinus lift, Dr. D. Jelušić



Preparation of lateral sinus window

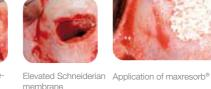



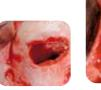

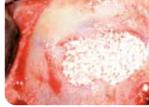



Situation six months excellent volume stability and radiological homogeneity

extended vertical bone defect

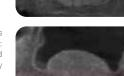

**DVT CONTROL** 



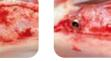

Re-entry six months Implant uncovering

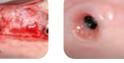

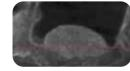

Covering with Jason®

<sup>&</sup>lt;sup>10</sup> Calvo-Guirad et al (2012). Histomorphometric and mineral degradation study of Osscerams: a novel biphasic B-tricalcium phosphate, in critical size defects in rabbits. Clinical Oral Implants Research, 2012, 23, 667-675.

<sup>11</sup> Jelušić et al. Monphasic β-TCP vs. biphasic HA/β-TCP in two.stage sinus floor augmentation procedures - a prospective randomized cliical trial. Clin Oral Impl Res. 00, 2016, 1-9 [Epub ahead of print]

CLINICAL APPLICATION OF MAXRESORB® CLINICAL APPLICATION OF MAXRESORB®

#### **CLINICAL CASE BY**

Dr. Steffen Kistler, Landsberg am Lech, Germany

#### SINUS LIFT WITH TWO-STAGE IMPLANTATION

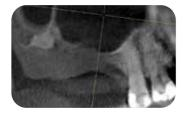

DVT control after sinusitis surgery, residual bone height one millimeter

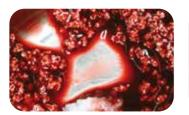

maxresorb® mixed with venous blood and collected bone chips

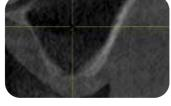

Transversal section to determine Access to the sinus cavity the depth of the sinus floor

Augmentation of the sinus wall

with a mixture of autologous

Primary stable insertion of

weeks

two implants after only eight

bone and maxresorb®

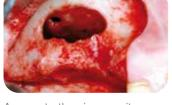

by a lateral approach, minor perforation of the Schneiderian membrane

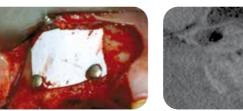

Covering of the sinus window with collprotect® membrane fixed with two pins

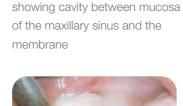

Post-operative DVT control

Covering of the perforation with

Jason® fleece

OPG control of implant insertion

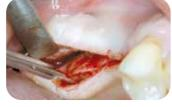

Uncovering of implants ten weeks post-operative

#### **CLINICAL CASE BY**

PD Dr. Jörg Neugebauer, Landsberg am Lech, Germany

#### **CIRCULAR BONE SPLITTING IN THE UPPER JAW**

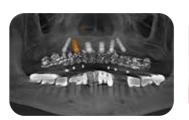

Three-dimensional implant planning with a radio-opaque scan template

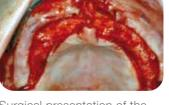

Surgical presentation of the alveolar ridge with reduced amount of horizontal bone available

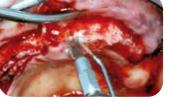

Deep bone splitting with oscillating saw in regio 15 to 25

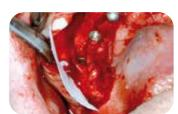

Positioning of collprotect® membrane for application of bone graft material

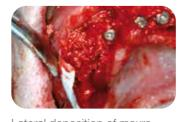

Lateral deposition of maxresorb® to prevent resorption of the vestibular wall

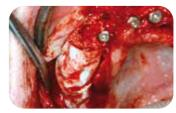

Covering of the augmentation site with the initially inserted membrane

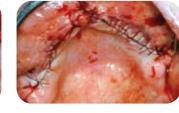

Tight wound closure with a continuous seam following the augmented ridge periost splitting

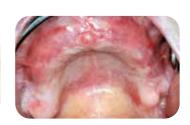

Complication-free healing of the

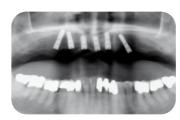

OPG control of inserted implants along the anterior sinus floor

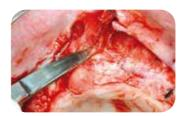

Re-entry surgery in combinati- Soft tissue situation after healing Inserted bridge with terminally on with vestibuloplasty to form with inserted abutments the vestibulum

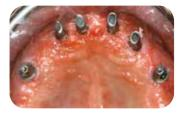

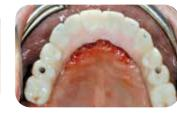

screwed and anteriorly cemented implants

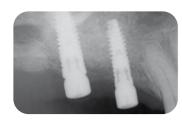

Consolidation of graft material

with minimal hyperplasia of

tation

sinus mucosa before implan-

X-ray control after uncovering, showing dense regeneration of the graft material



For easy application and optimal revascularization, the graft material should be mixed with blood collected from the defect, or with venous blood when larger volumes are needed.



To achieve an even contour when stabilizing bone splitting in lateral augmentations, the smaller granules (0.5 - 1.0 mm) should be used.

17

CLINICAL APPLICATION OF MAXRESORB® CLINICAL APPLICATION OF MAXRESORB®

#### **CLINICAL CASE BY**

Dr. Frank Kistler, Landsberg am Lech, Germany

# SINUS FLOOR ELEVATION WITH SIMULTANEOUS BONE SPLITTING

# **AND IMPLANTATION**

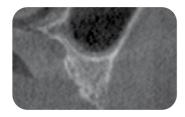

DVT image demonstrating horizontal and vertical amount of bone available

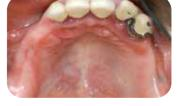

Reduced amount of bone on both sides of the upper jaw

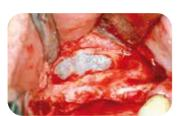

Surgical presentation of the ridge with mobilization of the sinus mucosa through a lateral window

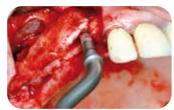

Splitting of the ridge after crestal osteotomy with bone condenser

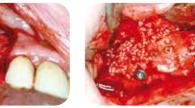

Augmentation of the sinus cavity and fixation of the lateral wall with maxresorb®

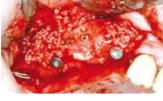

Lateral augmentation with maxresorb® and osteotomy site with with collprotect® membrane Jason® fleece

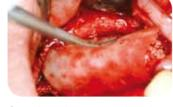

Covering of augmentation site

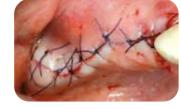

Single sutures for tight wound closure after periost splitting

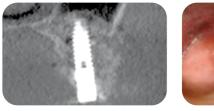

DVT image to control the inserted graft material

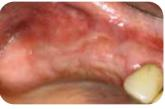

Control three months after augmentation of the alveolar

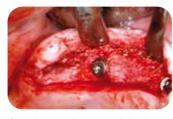

graft material with wide alveolar at re-entry surgery

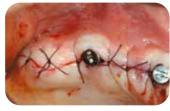

Good consolidation of the bone Reduction of mucosal situation

#### **CLINICAL CASE BY**

Dr. Georg Bayer, Landsberg am Lech, Germany

#### LATERAL AUGMENTATION

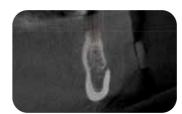

DVT image showing the reduced amount of bone available in the area of the mental foramen

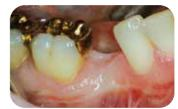

Lateral bone defect following root tip resection

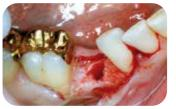

After preparation of the implant bed the thin vestibular wall is visible

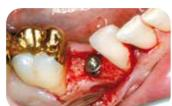

Insertion of implant in the reduced bone amount

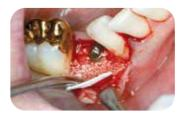

Lateral augmentation with maxresorb® and application of a dry collprotect® membrane

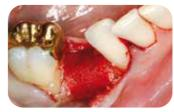

Complete covering of augmentation site and implant with the membrane

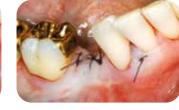

Wound closure by soft tissue expansion without vertical releasing incisions



Post-operative x-ray

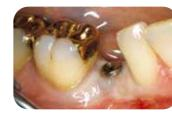

Stable keratinized gingiva after insertion of healing abutment at re-entry

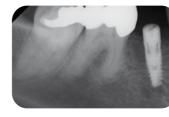

X-ray control at re-entry

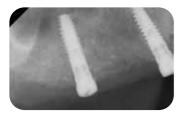

Crestally stable bone level at re-entry



For stabilization of bone splitting, a combined application of graft material and membrane shows the best long-term results.



For lateral augmentation with minimally invasive surgery, initial placement of a membrane and subsequent application of a graft material is advantageous.

CLINICAL APPLICATION OF MAXRESORB® INJECT

#### **CLINICAL CASE BY**

Prof. Dr. Daniel Rothamel, Clinic Mönchengladbach, University Düsseldorf, Germany

#### SINUS LIFT WITH TWO-STAGE IMPLANTATION

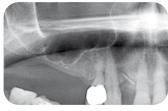

Pre-operative radiograph

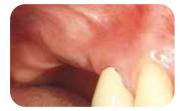

Clinical situation before sinus lift

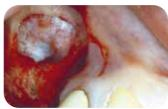

Preparation of a lateral sinus

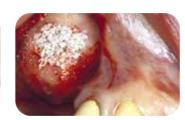

Filling of sinus cavity with maxresorb®

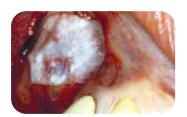

Covering with Jason® membrane

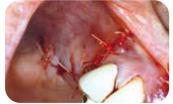

Tension-free wound closure with interrupted sutures

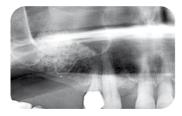

Post-operative radiograph to control applied grafting material

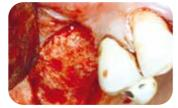

Good osseous integration of the maxresorb® particles without soft tissue ingrowth six months post-operatively at re-entry

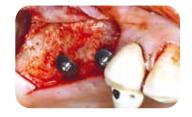

Stable insertion of two implants into sufficient bone matrix



Histology showing good integration of the maxresorb® particles into the newly formed bone matrix

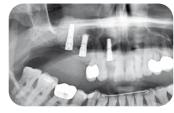

X-ray control after implantation



For sinus floor elevation, the large maxresorb® granules (particle size 0.8 - 1.5 mm) are especially suitable to gain sufficient space for osteogenesis and revascularization, even when larger volumes of the bone graft material are applied.

#### **CLINICAL CASE BY**

Dr. Frank Kistler, Landsberg am Lech, Germany

#### **INTERNAL SINUS LIFT**

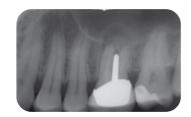

Endodontically treated tooth 26 with apical cyst formation

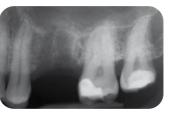

X-ray control before implantation with partially regenerated extraction socket

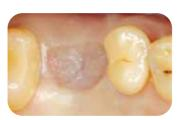

Presentation of the soft tissue situation before implantation

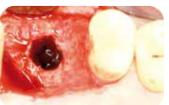

Preparation of the implant bed for internal sinus lift with bone condensor

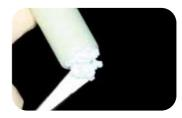

The maxresorb® inject paste is brought to instrument for application

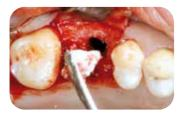

Insertion of maxresorb® inject for internal sinus lift

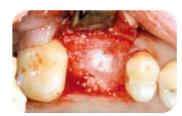

Augmentation of the sinus floor by a crestal approach

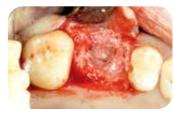

Insertion of maxresorb® inject with bone condenser

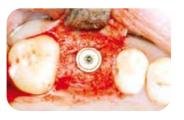

Inserted implant before wound closure

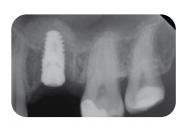

X-ray control clearly showing the inserted maxresorb® inject



For internal sinus lift, the moldable graft material maxresorb® inject is ideally applied by a lateral approach as no further mixing with blood is needed.

#### **CLINICAL CASE BY**

Dr. Damir Jelušić, Opatija, Croatia

#### **IMMEDIATE IMPLANT INSTALLATION**

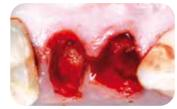

Extraction of tooth 14 and 15



Buccal dehiscence of the bone wall of tooth 14

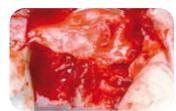

Osteotome technique with insertion of maxresorb® inject (transalveolar) at tooth 15

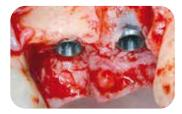

Immediate implant insertion in Placement of the healing abutextraction sockets of tooth 14 ments and 15

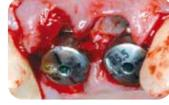

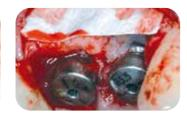

Placement of Jason® membrane at the buccal bone

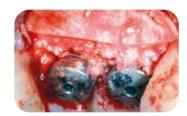

maxresorb® inject placed at buccal wall and protected by Jason® membrane

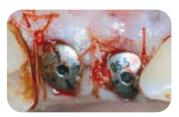

Wound closure and suturing

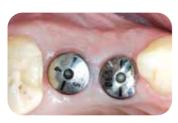

Tissue situation after five months of healing

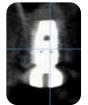

3D CBCT four months postoperative

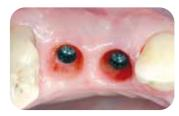

Situation after removal of healing Clinical view at control one year abutments

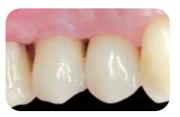

after surgery

#### **CLINICAL CASE BY**

Dr. Damir Jelušić, Opatija, Croatia

#### RIDGE PRESERVATION AND AUGMENTATION

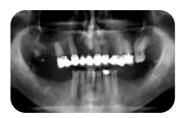

Preoperative x-ray

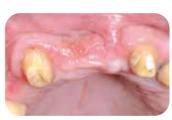

Clinical situation before surgery

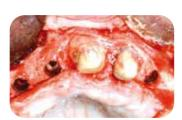

Implant insertion in regio 12, 11 and 23

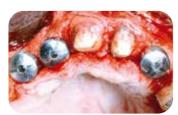

Insertion of healing caps

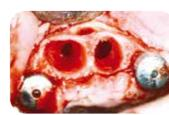

Extraction of tooth 21 and 22, defects of the buccal wall visible with maxresorb® inject

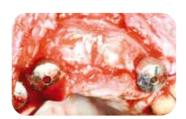

Filling of the extraction sockets

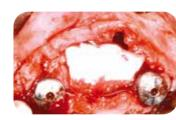

Covering of socket and buccal Wound closure and suturing wall with Jason® membrane

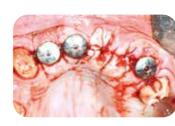

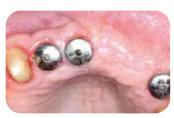

Situation after six months healing time

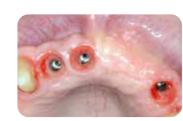

Situation after removal of healing caps

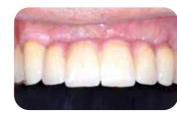

Final prosthetic restoration

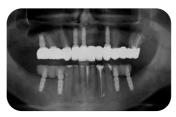

X-ray control eight months after extraction and implantation





# Innovation. Regeneration. Aesthetics.

soft tissue

education

hard tissue

botiss biomaterials GmbH Hauptstr. 28 15806 Zossen Germany

Tel.: +49 33769 / 88 41 985 Fax: +49 33769 / 88 41 986

www.botiss.com www.botiss-dental.com facebook: botissdental